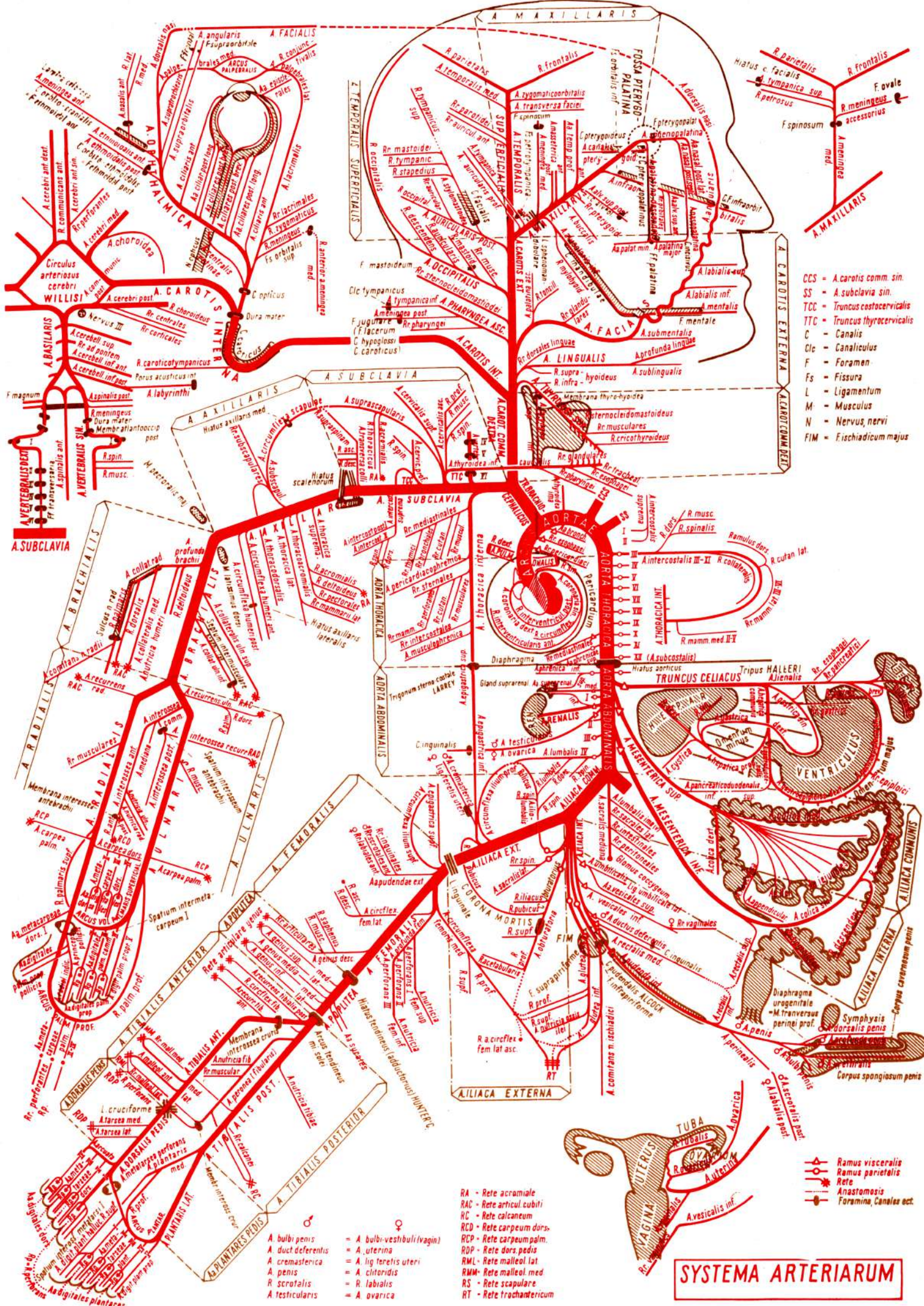




CCS = A. carotis comm. sin.
SS = A. subclavia sin.
TCC = Truncus costocervicalis
TTC = Truncus thyrocervicalis
C = Canalis
Cle = Canaliculus
F = Foramen
Fs = Fissura
L = Ligamentum
M = Musculus
N = Nervus, nervi
FIM = Fischidiacum majus

Ramus visceralis
Ramus parietalis
Rete
Anastomosis
Foramina, Canales ect.

RA = Rete acromiale
RAC = Rete articuli cubiti
RC = Rete calcaneum
RCD = Rete carpeum dors.
RCP = Rete carpeum palm.
RDP = Rete dors. pedis
RML = Rete malleoli lat.
RMM = Rete malleoli med.
RS = Rete scapulare
RT = Rete trochantericum

A bulbi penis
A duct deferentis
A cremasterica
A penis
A scrotalis
A testicularis
A bulbi-vestibuli (vagin)
A uterina
A lig. teretis uteri
A clitoridis
A ovarica

SYSTEMA ARTERIARUM