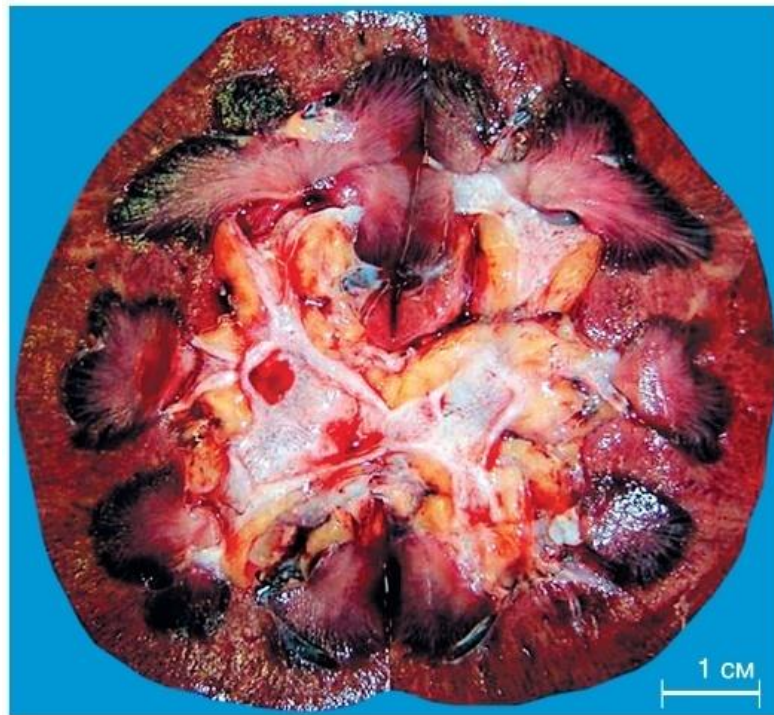




SHOCK. Kidney.



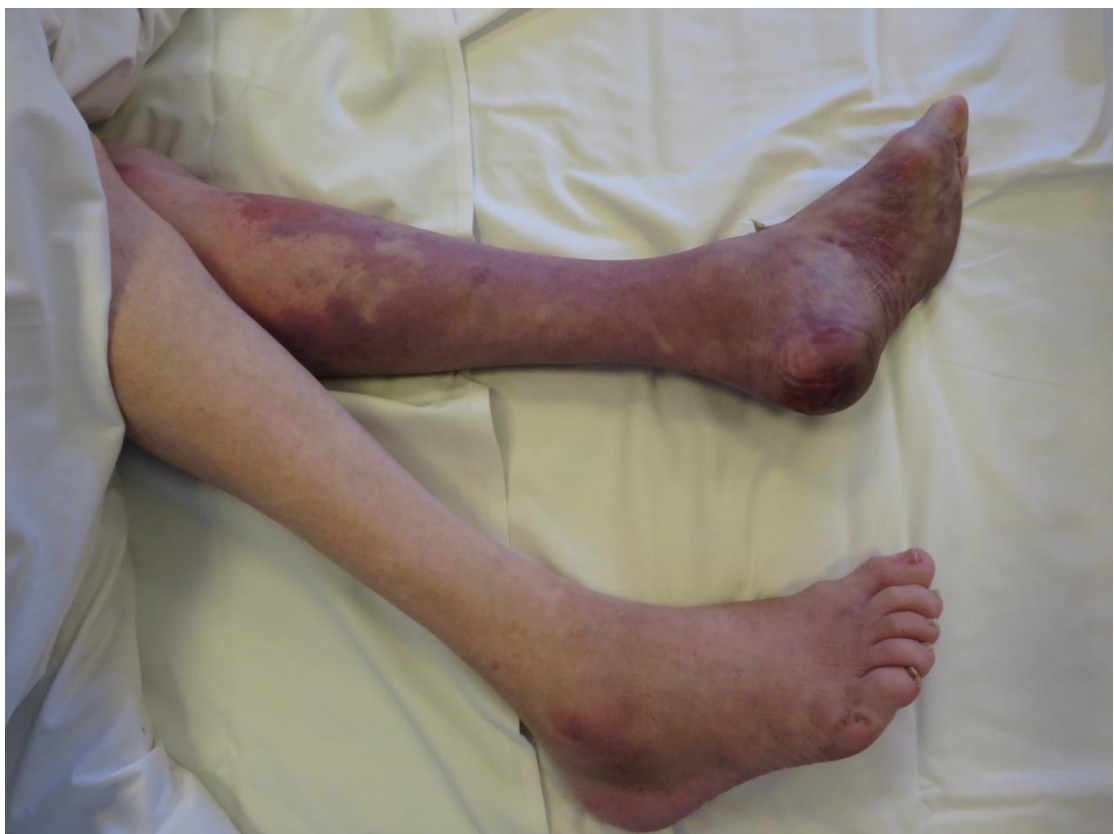

Crush syndrome with left lower extremity all tissue death from knee



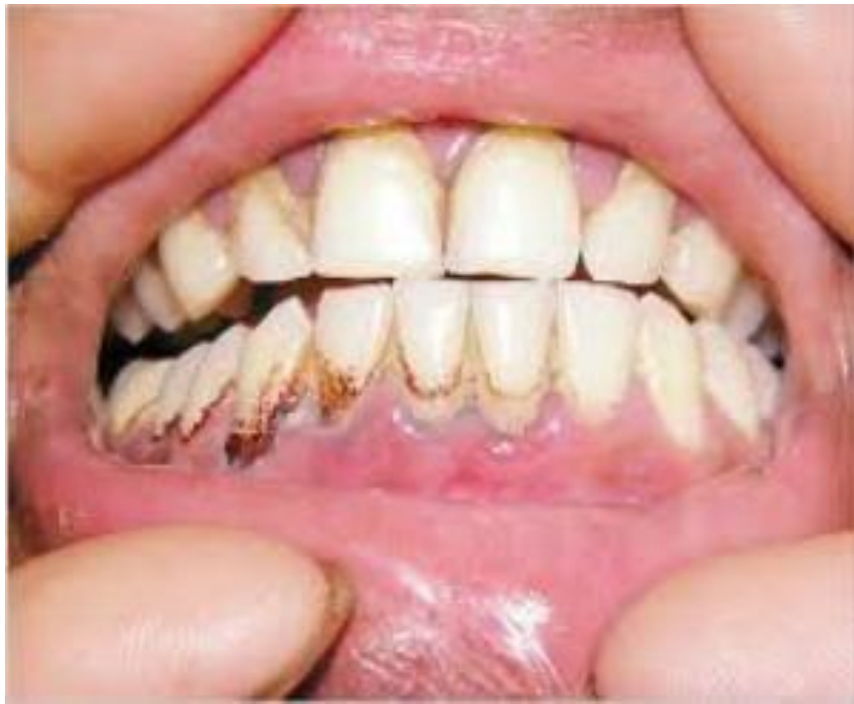

Vitamin C deficiency. Gingival bleeding.



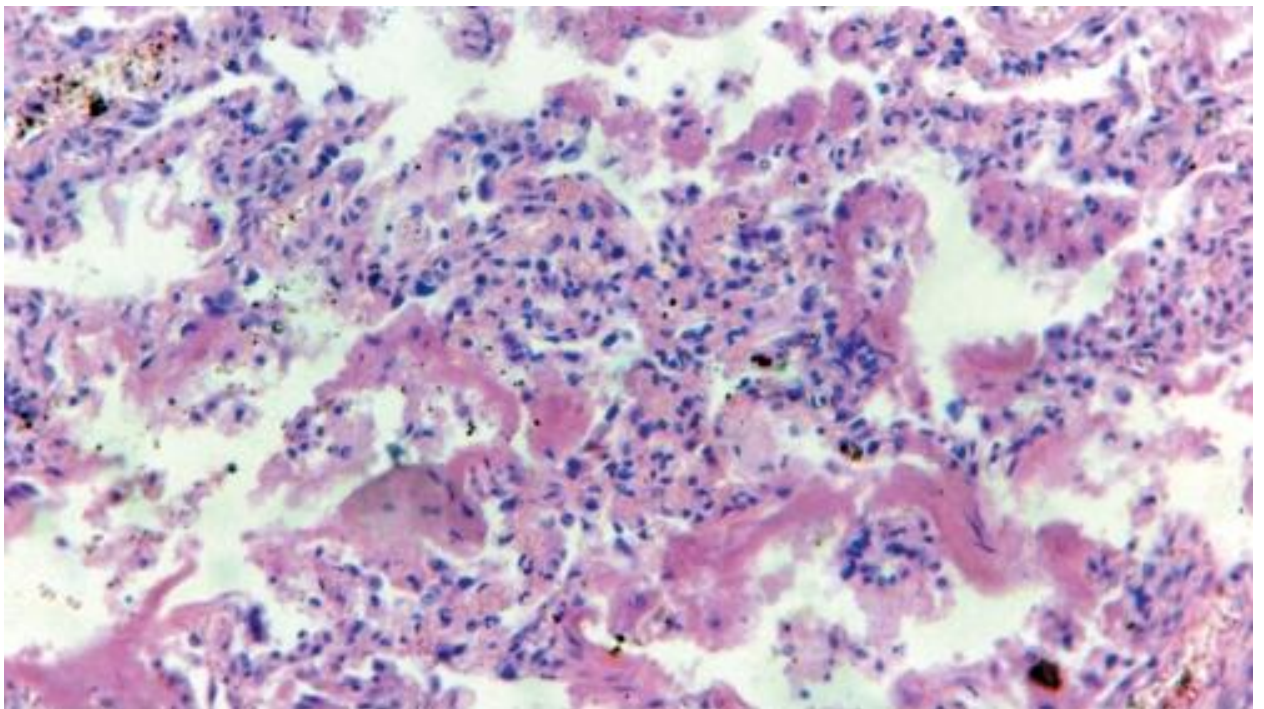

SHOCK. Lungs. Changes of diffuse alveolar damage



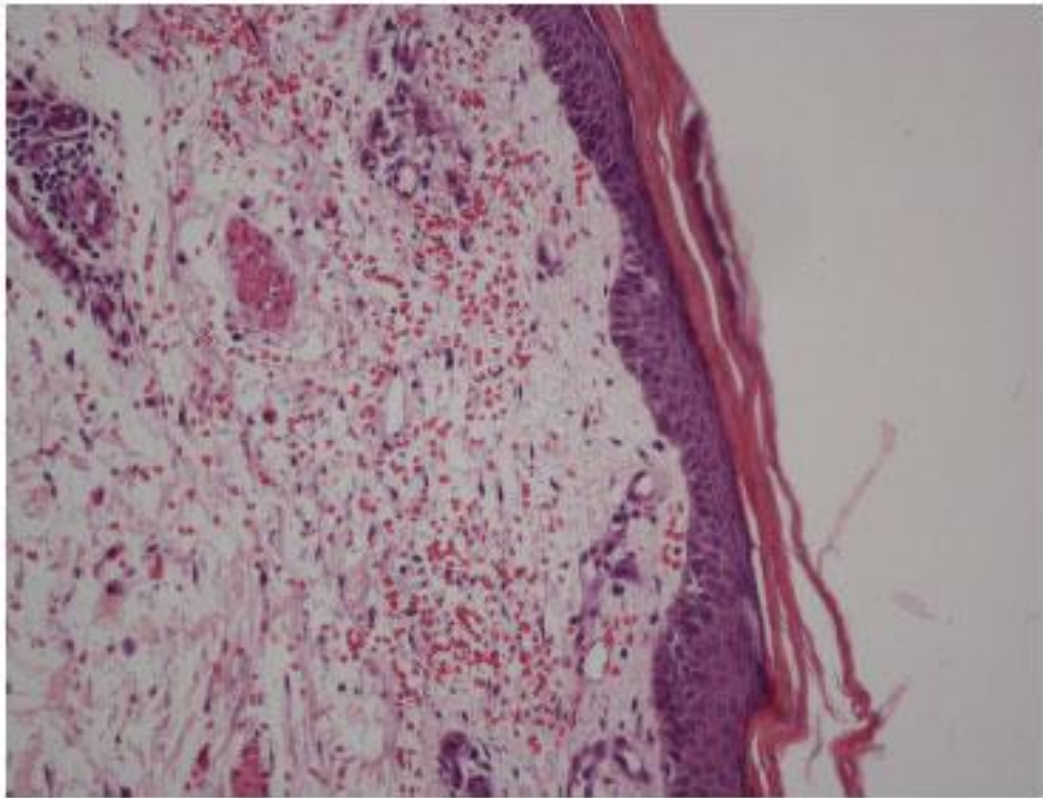

Vitamin C deficiency. Petechiae.



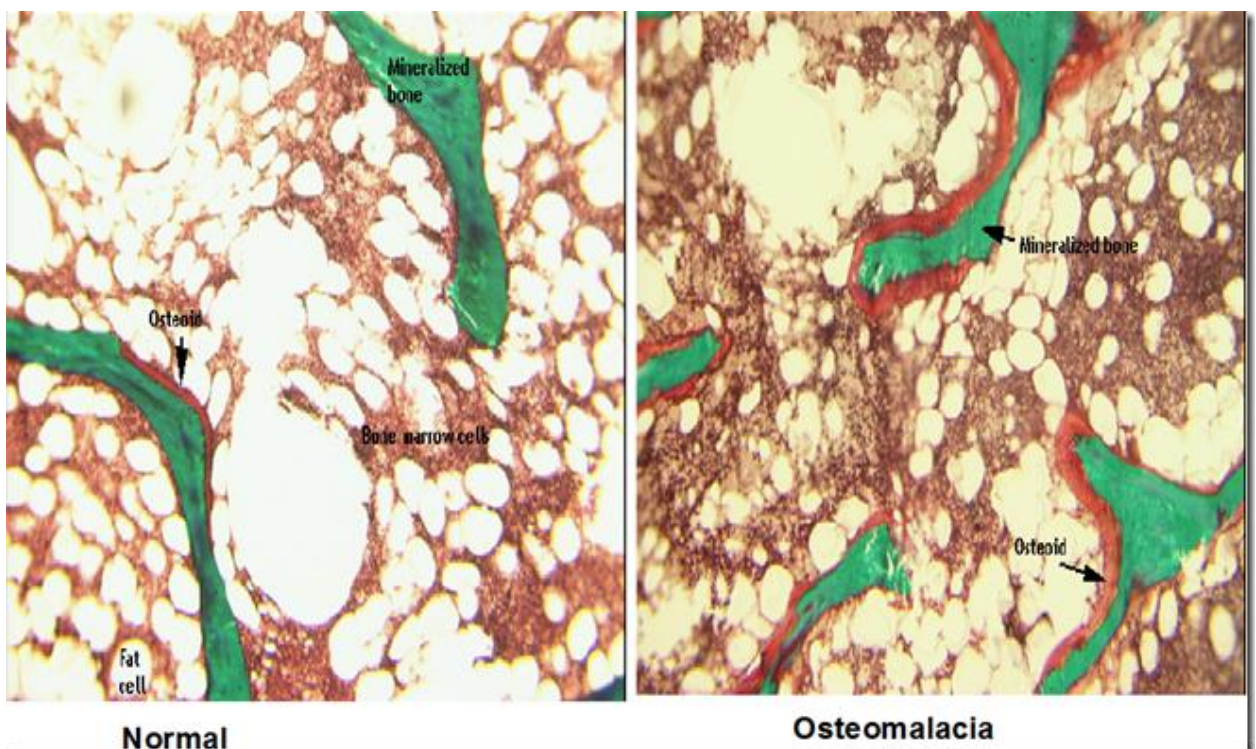

Vitamin D deficiency. Osteomalacia.