

#### volgograd The lower extremity medical university

Introduction. Gluteal region and hip joint.

Department for the operative surgery and topographic anatomy, VSMU

O.D. Chulkov, A.S. Mazunov, E.E. Pisareva, E.A. Barinova

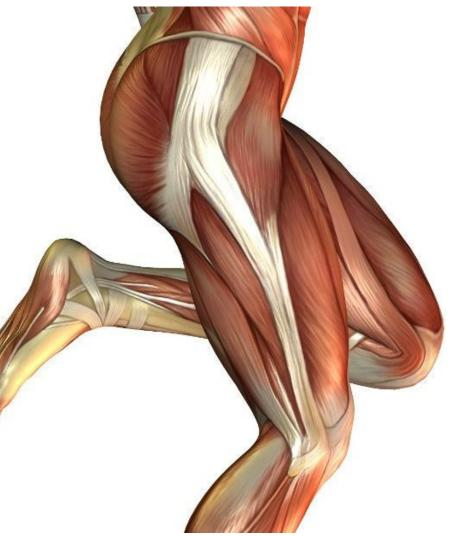

# Regions of the lower limb



The lower extremities or lower limbs are built for support and propulsion. They are extensions from the trunk specialized to support body weight as well as maintain balance. The lower limbs are conventionally described to include transitional regions between the trunk and the free lower limbs

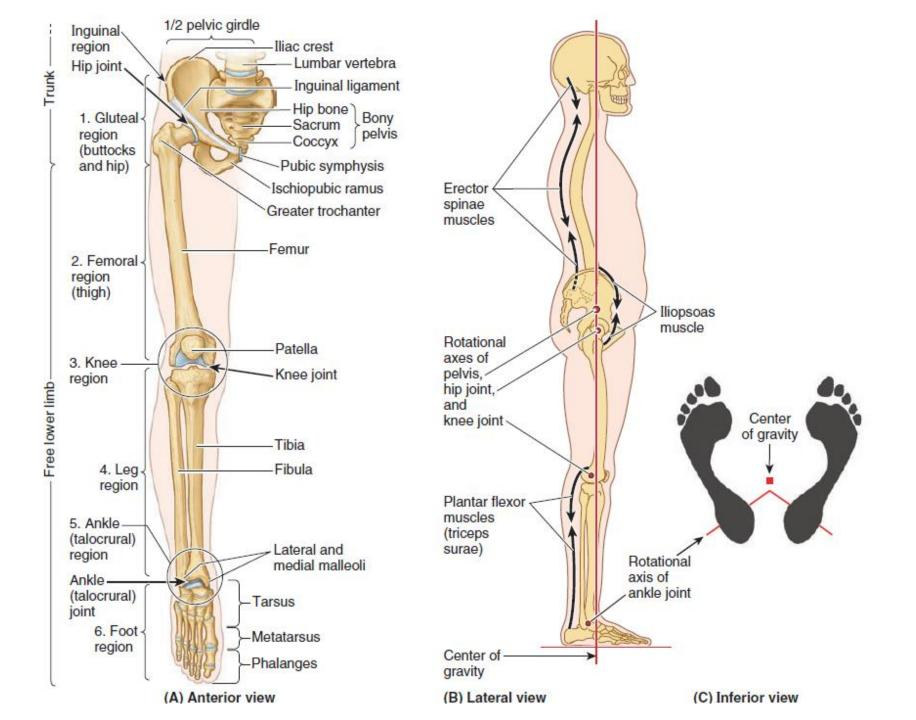



Each mature **hip bone** is formed by the fusion of three primary bones: *ilium, ischium,* and *pubis*. At puberty, these bones are still separated by a **triradiate cartilage**. The cartilage disappears and the bones begin to fuse at 15 to 17 years of age; fusion is complete between 20 and 25 years of age.

# Parts of hip bone of a 13-year-old.

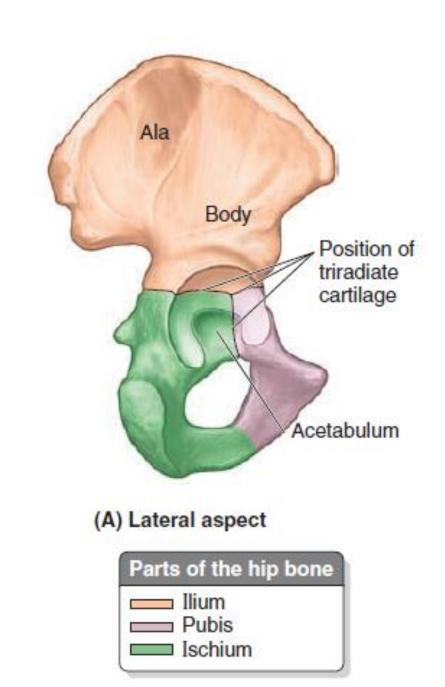

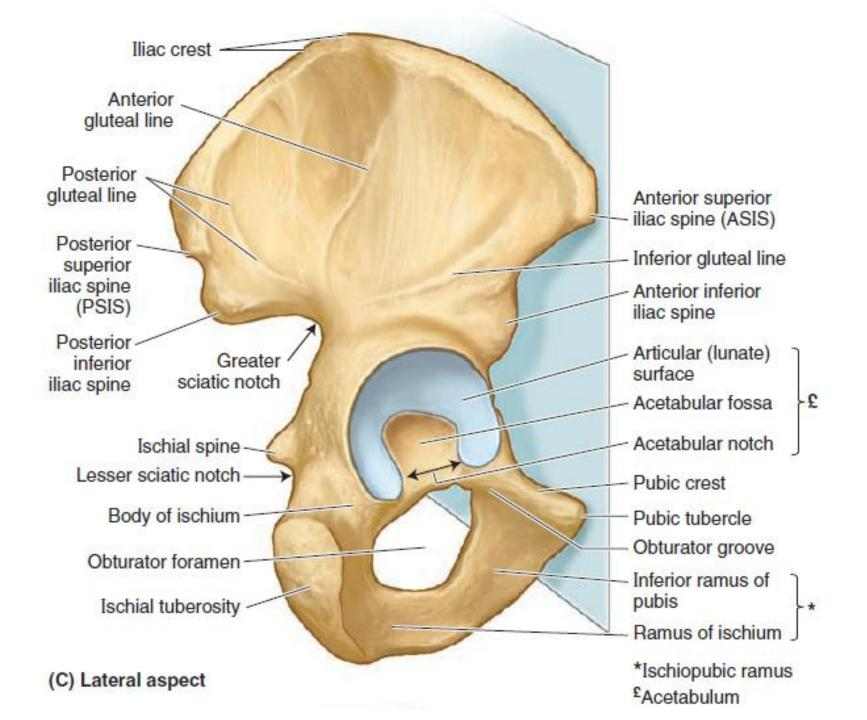

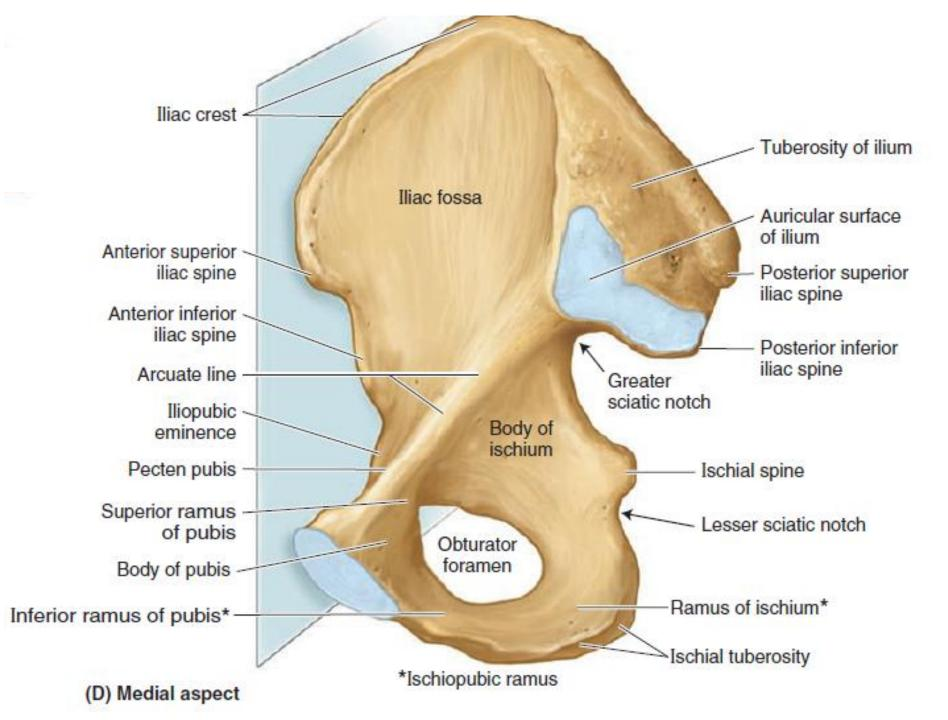



The femur is the longest and heaviest bone in the body. The femur consists of a shaft (body) and superior or proximal and inferior or distal ends. Most of the shaft is smoothly rounded, except for a prominent double-edged ridge on its posterior aspect, the linea aspera, which diverges inferiorly.

The proximal end of the femur consists of a head, neck, and greater and lesser trochanters.



The head of the femur is covered with articular cartilage, except for a medially placed depression or pit, the fovea for the ligament of the head. The neck of the femur is trapezoidal; the narrow end supports the head and its broader base is continuous with the shaft. Where the neck joins the shaft are two large, blunt elevations— the trochanters.



The intertrochanteric line is a roughened ridge running from the greater to the lesser trochanter. A similar but smoother ridge, the **intertrochanteric crest**, joins the trochanters posteriorly. The distal end of the femur ends in two spirally curved femoral condyles (medial and lateral). The femoral condules articulate with the tibial condules to form the knee joint.

#### The femur

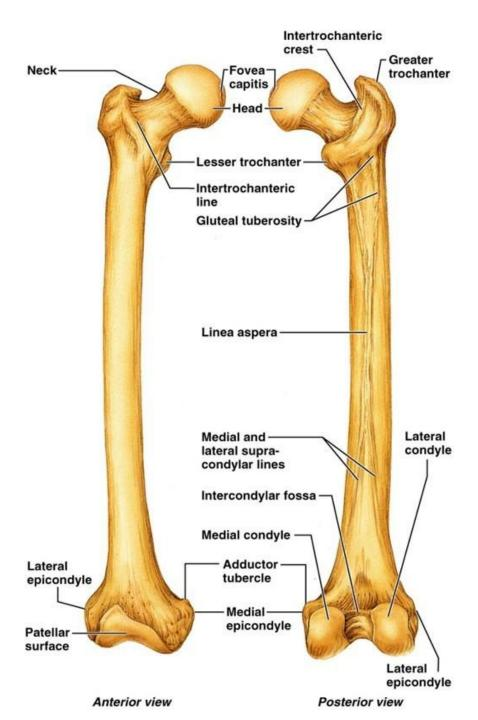



The proximal femur is bent, making the femur L-shaped, so that the long axis of the head and neck project superomedially at an angle to that of the obliquely oriented shaft. This obtuse angle of inclination in the adult is 115 to 140 degrees, averaging 126 degrees. The angle is less in females because of the increased width between the acetabula and the greater obliquity of the shaft.



The angle of inclination allows greater mobility of the femur at the hip joint because it places the head and neck more perpendicular to the acetabulum. This is advantageous for bipedal walking; however, it imposes considerable strain on the neck of the femur. Fractures of the neck may occur in older people as a result of a slight stumble if the neck has been weakened by osteoporosis.

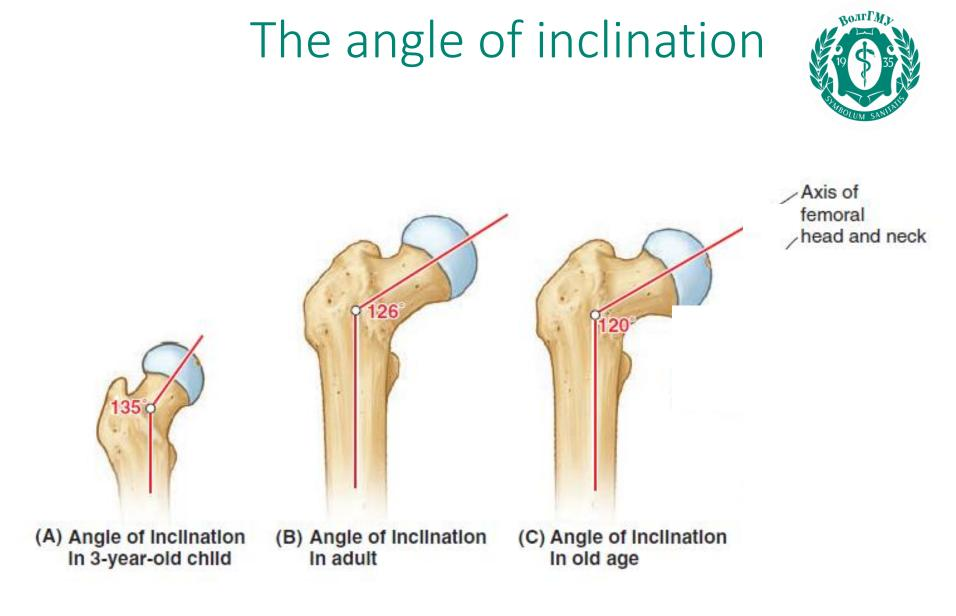

The angle of inclination

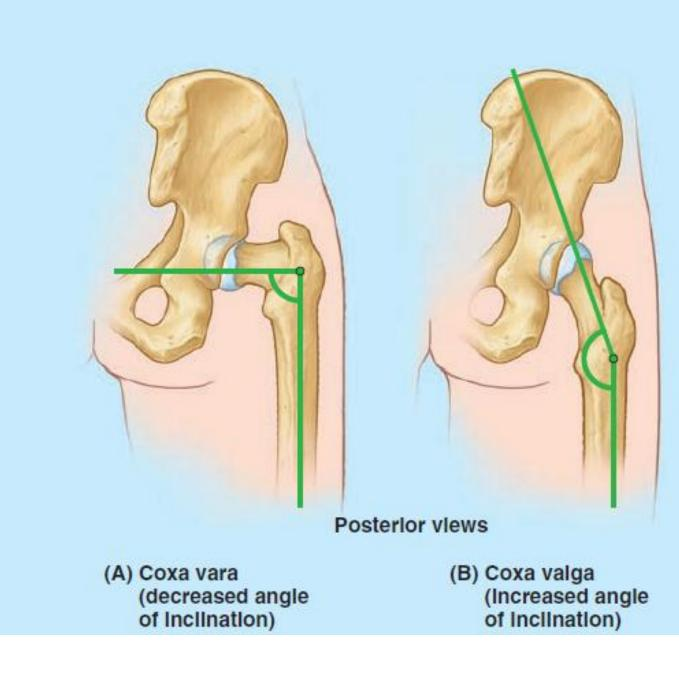

# The angle of inclination



The angle of inclination varies with age, sex, and development of the femur (e.g., consequent to a congenital defect in ossification of the femoral neck). It also may change with any pathological process that weakens the neck of the femur (e.g., rickets). When the angle of inclination is decreased, the condition is coxa vara; when it is increased, the condition is coxa valga. Coxa vara causes a mild passive abduction of the hip

# The torsion angle



When the femur is viewed superiorly, so that the proximal end is superimposed over the distal end, it can be seen that the axis of the head and neck of the femur and the transverse axis of the femoral condyles intersect at the long axis of the shaft of the femur, forming the torsion angle, or angle of declination. The mean torsion angle is 7 degrees in males and 12 degrees in females.

#### The torsion angle



The torsion angle, combined with the angle of inclination, allows rotatory movements of the femoral head within the obliquely placed acetabulum to convert into flexion and extension, abduction and adduction, and rotational movements of the thigh.

#### The torsion angle



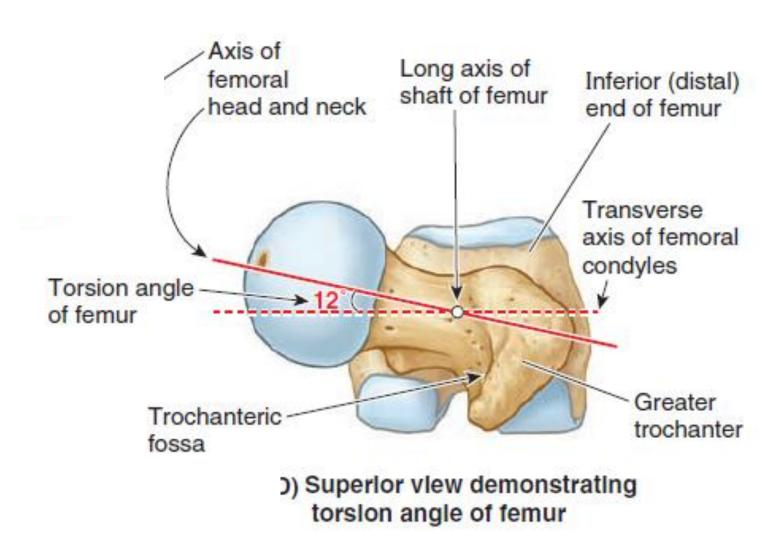

An overview of bones of the lower extremity

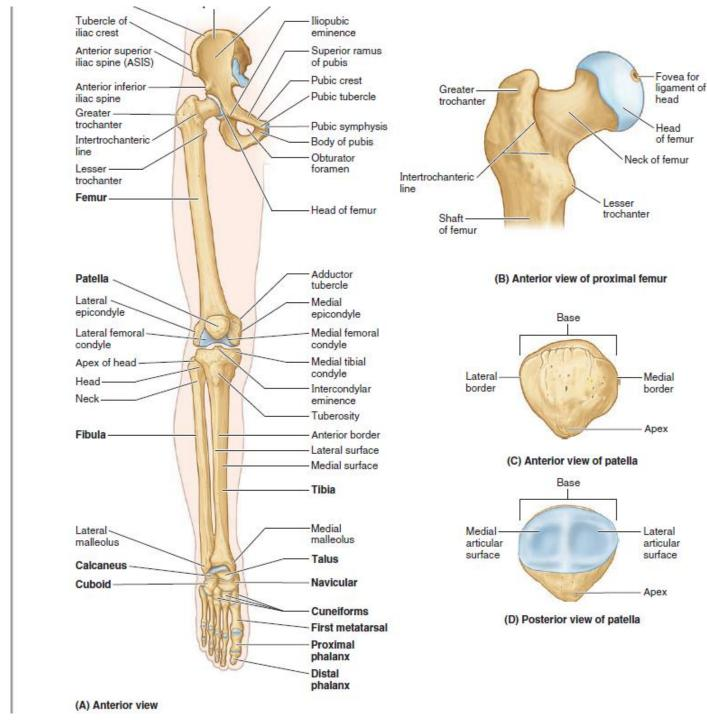

#### An overview of bones of the lower extremity

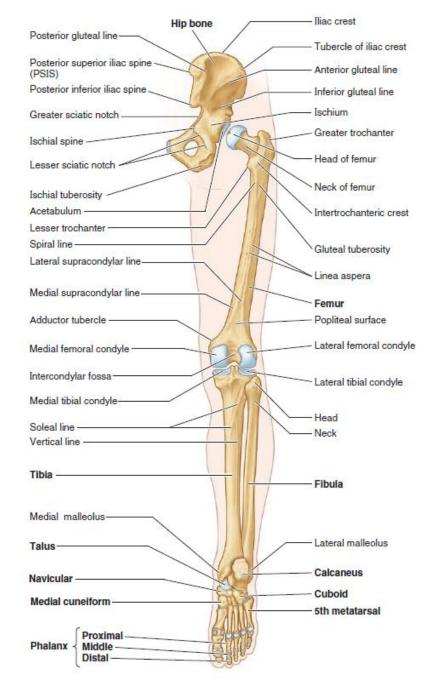

(E) Posterior view



#### The landmarks of the lower extremity

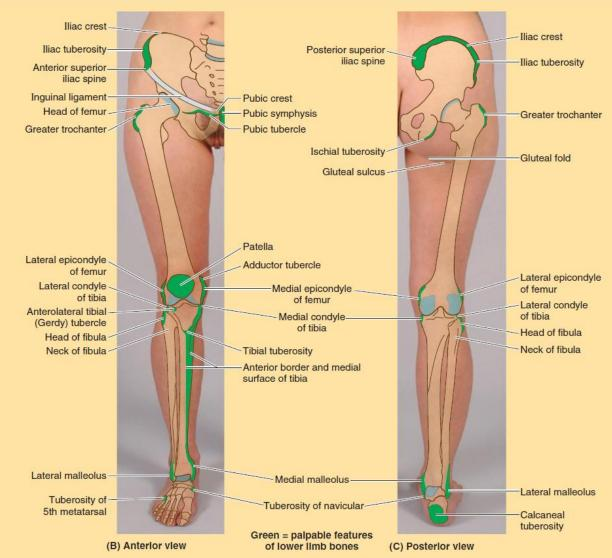

# Regions of the lower limb



Therefore, the lower limbs comprise the following six regions:

- Buttock or gluteal region
- Thigh or femoral region
- Knee or knee region
- Leg or leg region
- Ankle or talocrural region
- Foot or foot region

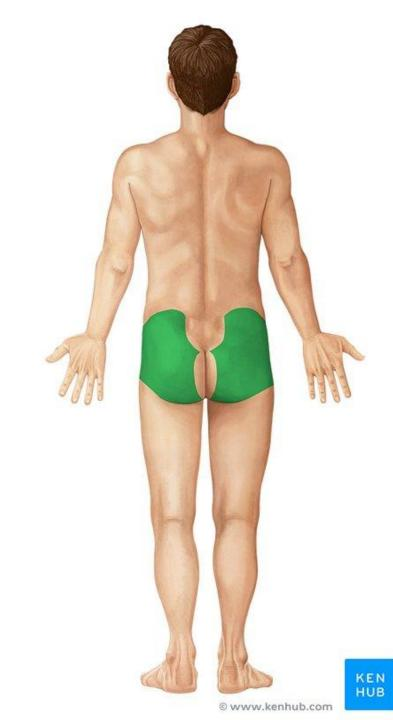



#### **Gluteal region**

### **Gluteal region**

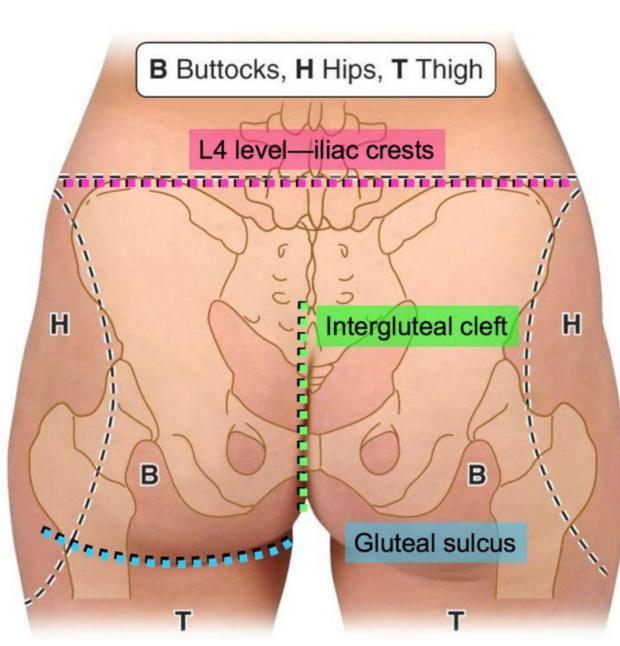



#### **Gluteal region** Surface landmarks



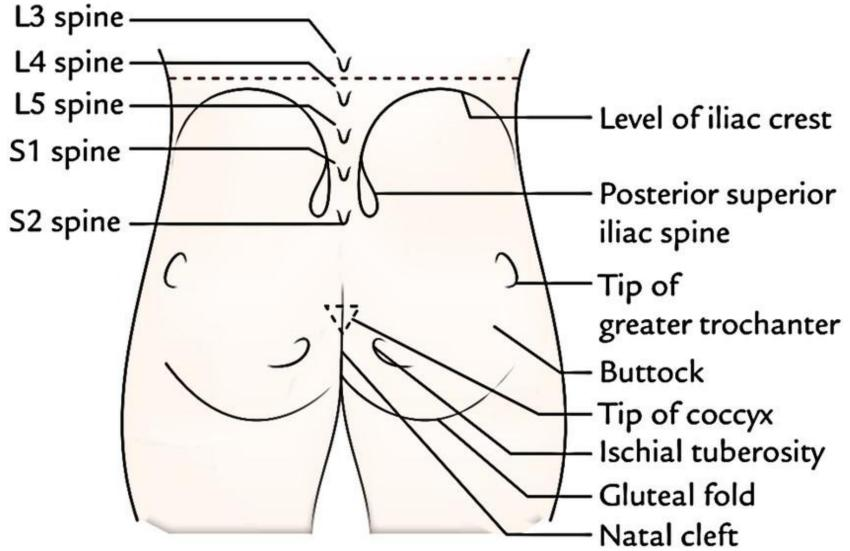





Buttock: It's a round bulge on the posterior aspect of the gluteal region.

Gluteal fold: It's a transverse skin crease, which creates the lower limit of the gluteal region. It's generated by a linear adherence of the skin to the deep fascia, obliquely across the inferior border of gluteus maximus.





Natal cleft: It's a midline cleft between the 2 buttocks, which starts at the level of the third spine of the sacrum and deepens inferiorly with lower sacral spines and coccyx being located in its floor.

Coccyx: It is located just behind the anal orifice and can be recognized by its comparative freedom under pressure.





- Posterior superior iliac spine (PSIS): It is located in a skin dimple in the level of second sacral (S2) spine.
- Ischial tuberosity: It's a rounded bony mass on which one sits. It is located below the PSIS in precisely the same vertical plane at a lower level in relation to the tip of coccyx. It can be felt by pressing your fingers upward into the medial part of the gluteal fold. It's 5 cm above the gluteal fold and about same distance from the midline.





Tip of greater trochanter: It is located just in front of hollow on the side of hip, about 1 hand's width below the tubercle of iliac crest.

Iliac crest: It can be felt as a curved bony ridge in a groove at the lower limit/margin of the waistline. The maximum point of iliac crest corresponds to the interval between the spines of L3 and L4 vertebrae.

#### **Gluteal region**



The superficial fascia in the gluteal region is thick and includes considerable subcutaneous fat especially in adult females, that is responsible for a characteristic round contour of the buttock in them.

#### **Gluteal region** Cutaneous nerves



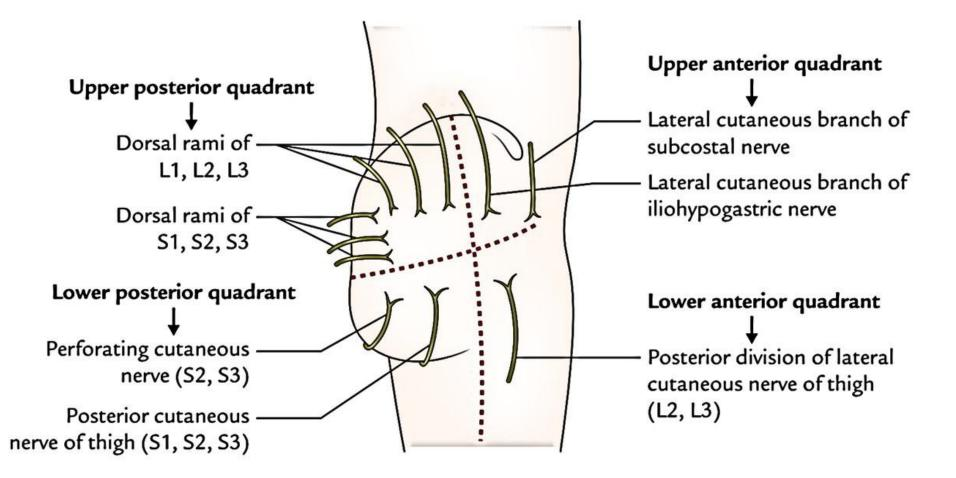





The cutaneous nerves of the gluteal region are originated from several sources, and converge in this region from all the directions. The cutaneous innervation of the gluteal region is split into 4 quadrants- upper anterior, upper posterior, lower anterior, and lower posterior.

#### **Gluteal region** Cutaneous nerves



Upper anterior quadrant is supplied by the:

- 1. lateral cutaneous branch of subcostal nerve (T12), and
- 2. lateral cutaneous branch of iliohypogastric nerve (L1).

Upper posterior quadrant is supplied by the:

1. cutaneous branches from dorsal rami of upper 3 lumbar nerves (L1, L2, L3) and upper 3 sacral nerves (S1, S2, S3).





Lower anterior quadrant is supplied by the:

 posterior section of lateral cutaneous nerves of the thigh (L2, L3).

Lower posterior quadrant is supplied by the:

- 1. posterior cutaneous nerves of the thigh (S1, S2, S3), and
- 2. perforating cutaneous nerves (S2, S3).

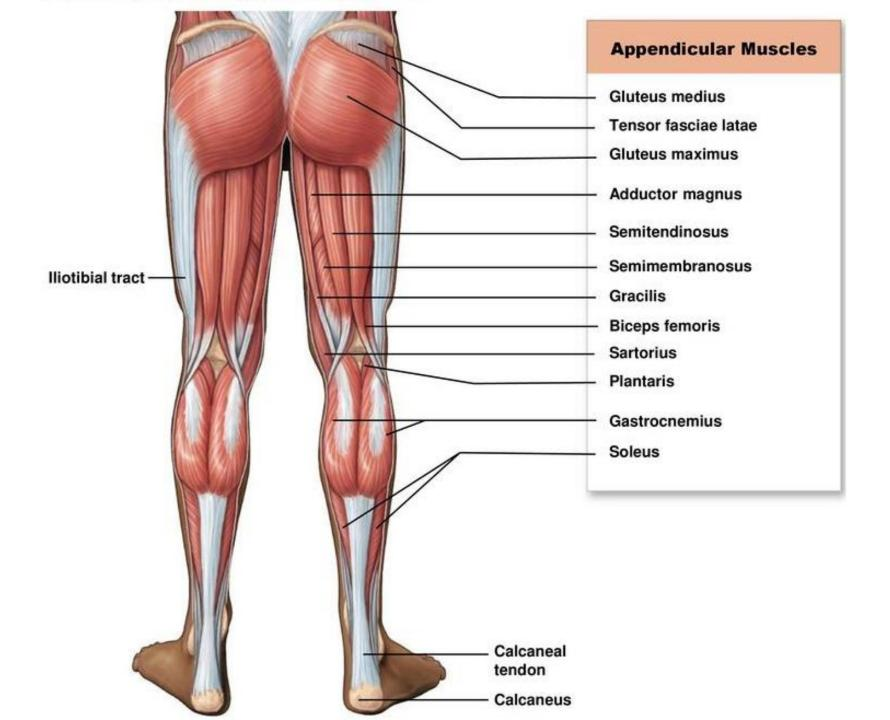

The parts of the bony pelvis—hip bones, sacrum, and coccyx are bound together by gluteal ligaments. The sacrotuberous and sacrospinous ligaments convert the sciatic notches in the hip bones into the greater and lesser sciatic foramina

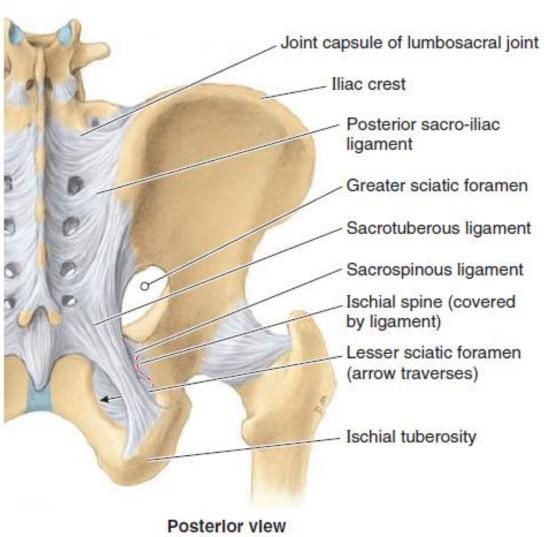

#### **Gluteal ligaments**

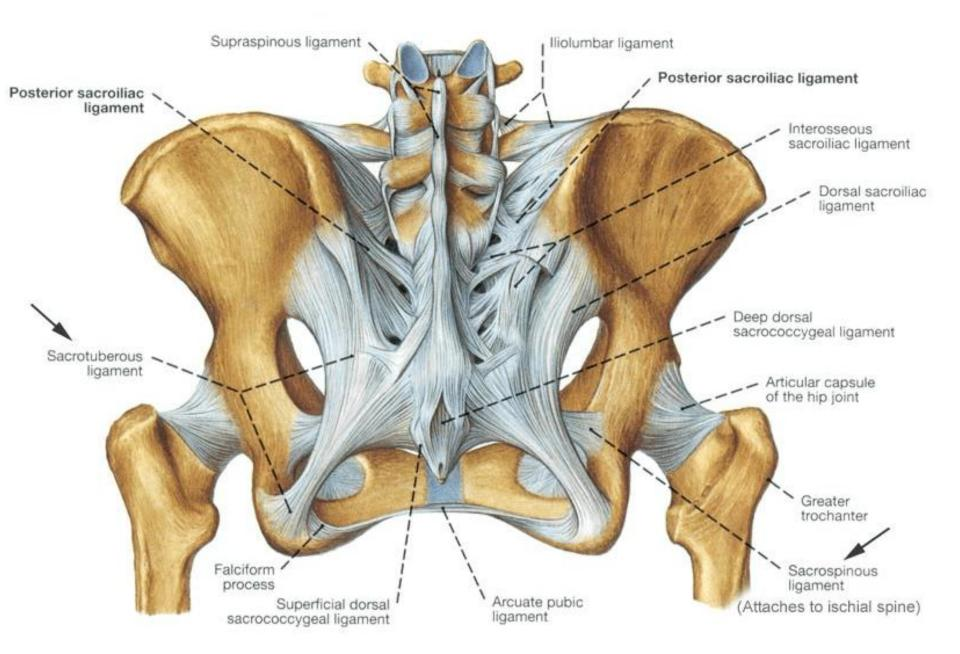

#### **Gluteal ligaments**

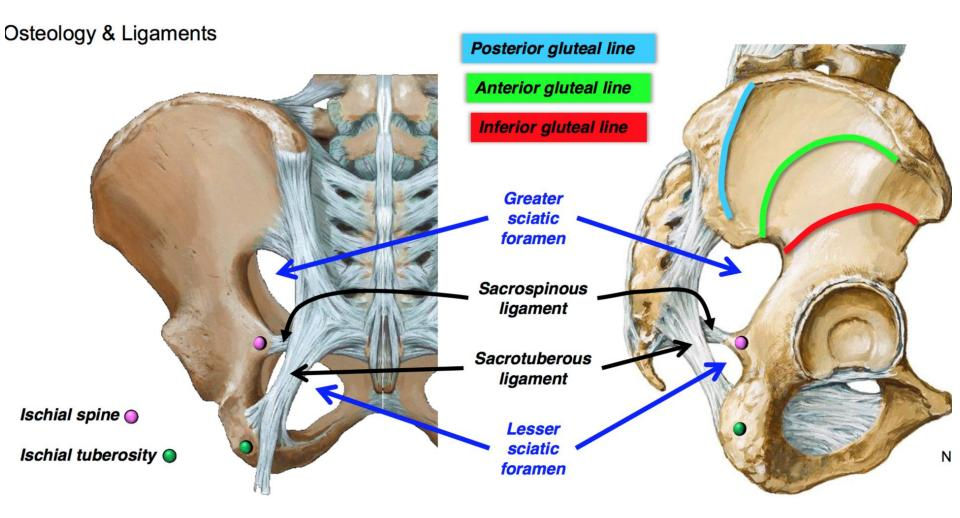



The parts of the bony pelvis—hip bones, sacrum, and coccyx—are bound together by *gluteal ligaments*. The **sacrotuberous** and sacrospinous ligaments convert the sciatic notches in the hip bones into the greater and lesser sciatic foramina. The greater sciatic foramen is the passageway for structures entering or leaving the pelvis, whereas the lesser sciatic foramen is a passageway for structures entering or leaving the perineum.



It is helpful to think of the greater sciatic foramen as the "door" through which arteries and nerves leave the pelvis and enter the gluteal region, with veins coursing in the opposite direction.



The gluteal region lies behind the pelvis, and extends from the iliac crest to the gluteal fold (fold of the buttock), which is the posterior horizontal crease line of the hip joint. Various muscles, nerves, and vessels emerge from the pelvis to enter the lower limb in this region.



The muscles of the region are the:

- three gluteal muscles gluteus maximus, gluteus medius and gluteus minimus, which is the smallest of all three
- the deeply situated piriformis muscle, obturator internus muscle, superior gemellus, inferior gemellus, quadratus femoris muscle



- The bony and ligamentous features of the region include the back of the sacrum and hip bone, the upper end of the femur, and the sacrotuberous and sacrospinous ligaments. Thus, the gluteal muscles constitute the bulk of this region.
- Because of the location of the gluteal region, it is considered a transitional region between the trunk and the free lower limbs.



The main actions of the gluteus maximus are extension and lateral rotation of the hip joint. It functions primarily between the flexed and the standing positions, as when rising from the sitting position, straightening from the bending position, walking uphill and upstairs, and running. The gluteus medius and minimus are abductors and medial rotators of the thigh.

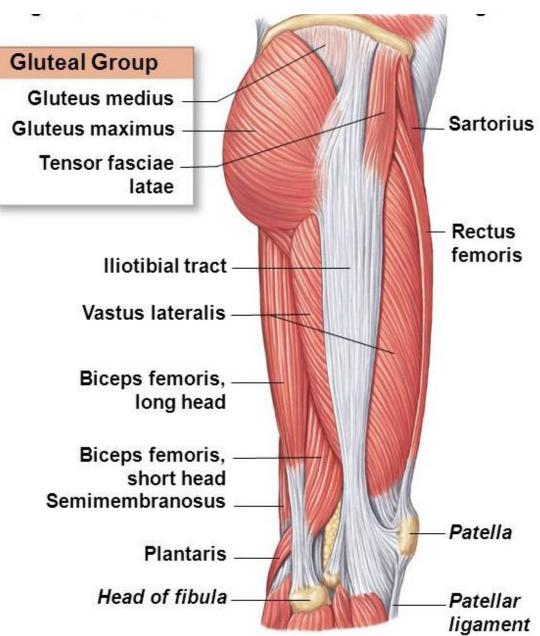

BOJILLA SWUMS

The tensor fasciae latae is an abductor and medial rotator of the hip joint; however, it generally does not act independently.

To produce flexion, it acts in concert with the iliopsoas and rectus femoris.



The piriformis, obturator internus, superior and inferior gemelli, and quadratus femoris muscles, covered by the inferior half of he gluteus maximus, are lateral rotators of the thigh, but they also stabilize the hip joint, working with the strong ligaments of the hip joint to steady the femoral head in the acetabulum.



In evolution, the development of a prominent gluteal region is closely associated with the assumption of bipedalism and an erect posture. Modification of the shape of the femur necessary for bipedal walking allows the superior placement of the abductors of the thigh into the gluteal region.

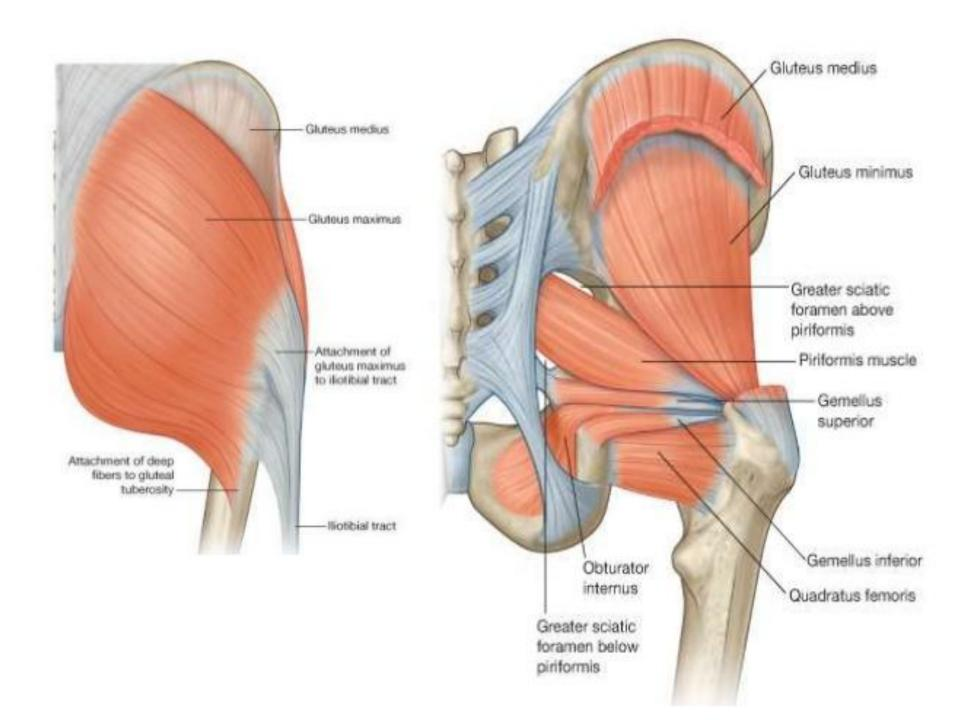

Gluteal muscles. Second (part) and third layers. Posterior view

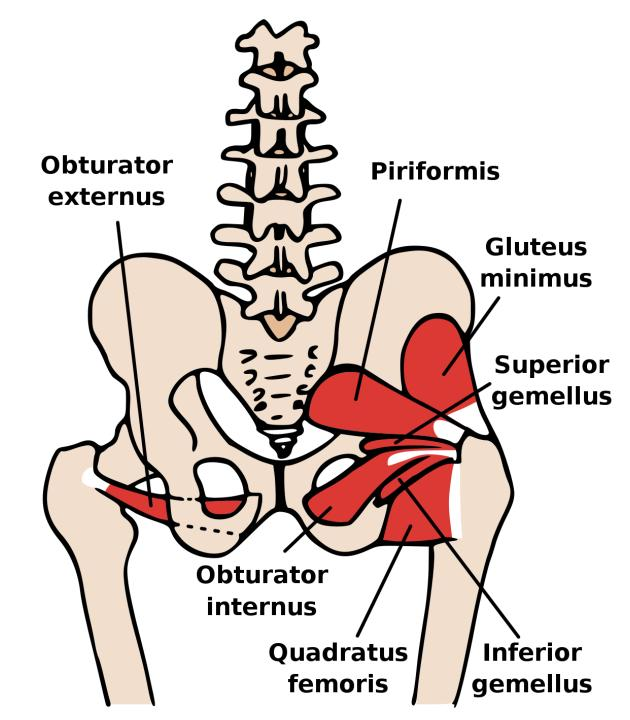

#### Superficial and Deep Dissection of the Gluteal Region

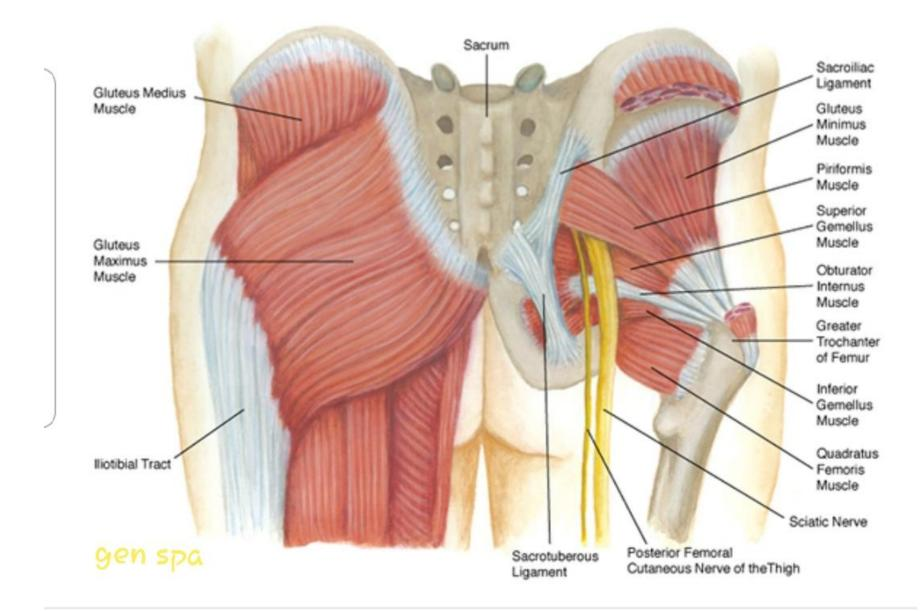

Gluteal muscles. Muscle attachments

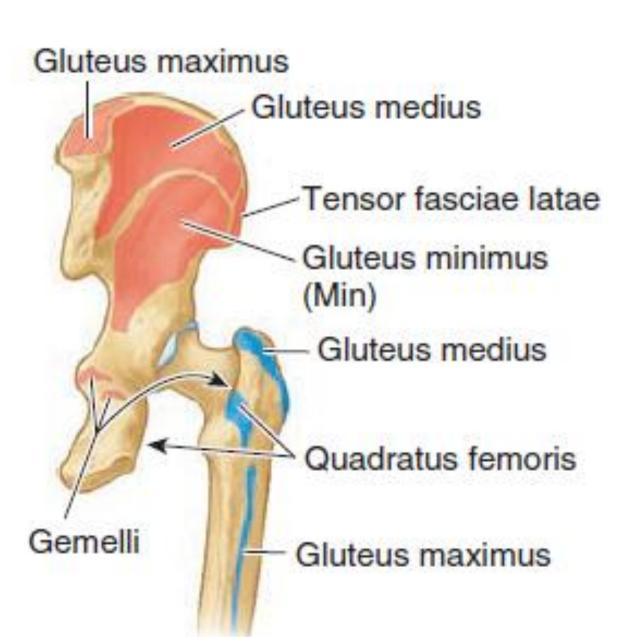

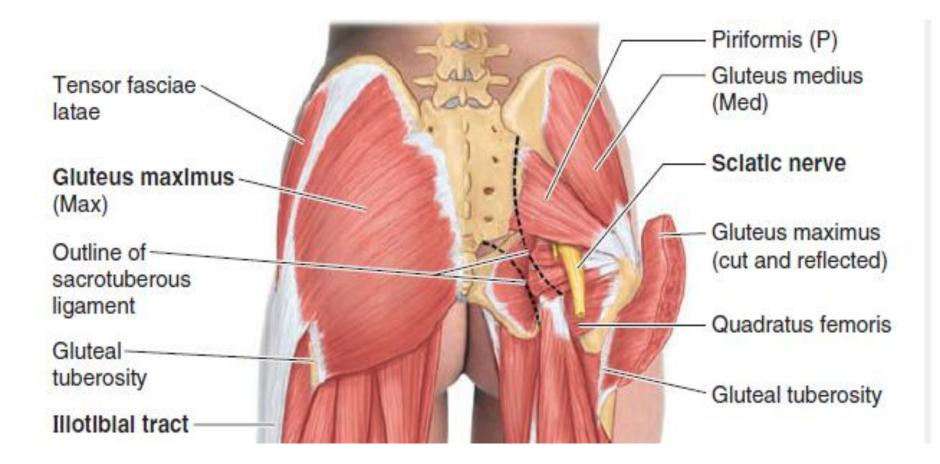

Gluteal bursae, flattened membranous sacs containing a capillary layer of synovial fluid, separate the gluteus maximus from adjacent structures

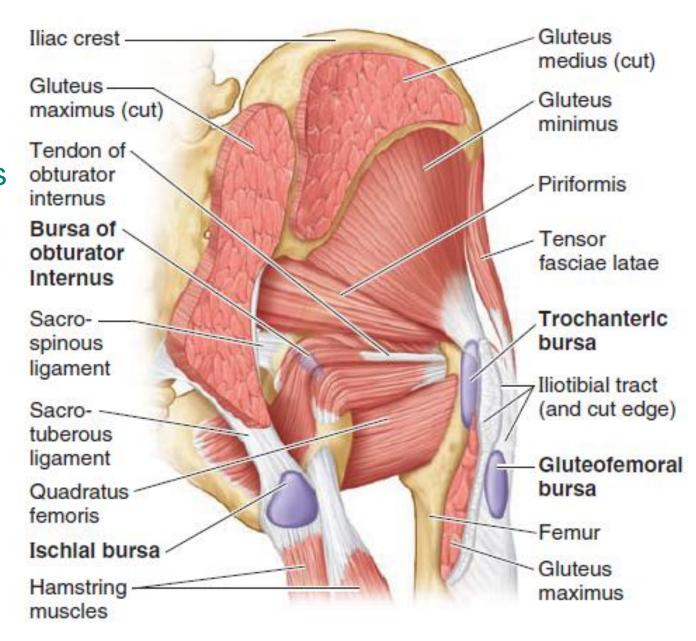

## **Gluteal bursae**



The bursae are located in areas subject to friction—for example, between a muscle and a bony prominence—to reduce friction and permit free movement.

## **Gluteal bursae**



The bursae associated with the gluteus maximus are as follows:

- The **trochanteric bursa** separates the deep aspect of the gluteus maximus from the greater trochanter of the femur.
- The **ischial bursa** separates the inferior border of the gluteus maximus from the ischial tuberosity.
- The **gluteofemoral bursa** separates the iliotibial tract from the superior part of the proximal attachment of the vastus lateralis.

Course of arteries and nerves in gluteal region and posterior thigh

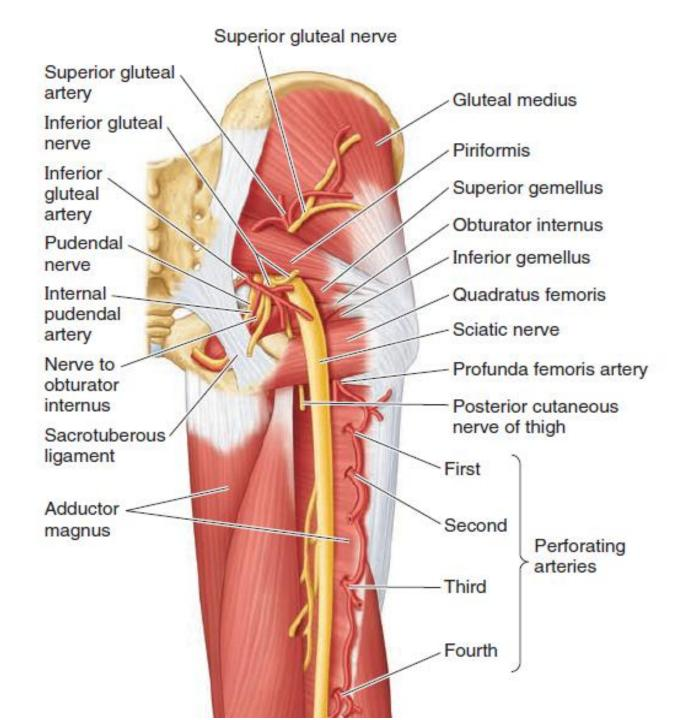



Several nerves arise from the sacral plexus and either supply the gluteal region (e.g., superior and inferior gluteal nerves) or pass through it to supply the perineum (e.g., pudendal nerve) and thigh (e.g., sciatic nerve). The skin of the gluteal region is richly innervated by the superficial gluteal nerves: the superior, middle, and inferior clunial nerves

# Nerves in gluteal region (superficial innervation)



Superior clunial nerves (posterior rami)

r

Medial clunial S1nerves S2-(posterior rami) S3-

Cutaneous branches of obturator nerve Lateral cutaneous branch of iliohypogastric nerve

Lateral cutaneous nerve of thigh

Inferior clunial nerves

Lateral cutaneous nerve of thigh

# Nerves in gluteal region (superficial innervation)



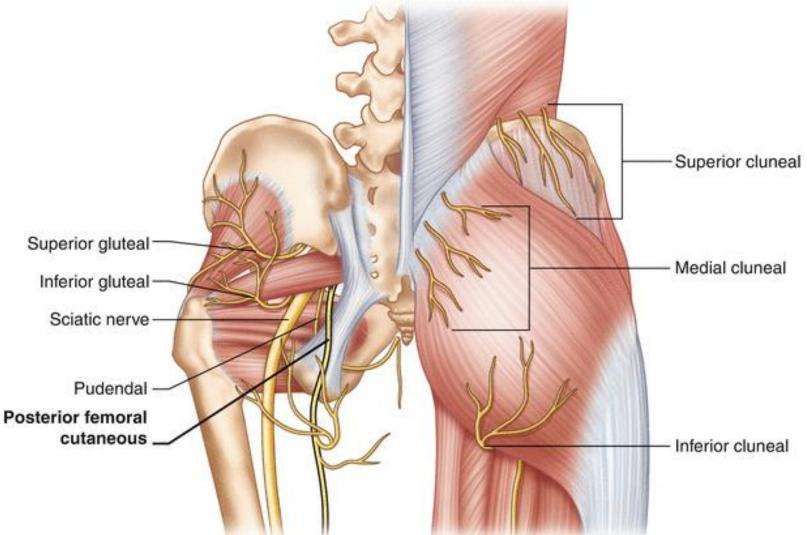



The deep gluteal nerves are the sciatic, posterior cutaneous nerve of the thigh, superior gluteal and inferior gluteal nerves, nerve to the quadratus femoris, pudendal nerve, and nerve to the obturator internus.



All of these nerves are branches of the sacral plexus and leave the pelvis through the greater sciatic foramen. Except for the superior gluteal nerve, they all emerge inferior to piriformis muscle (infrapiriform foramen). The the pudendal nerve supplies no structures in the gluteal region; it exits the region via the lesser sciatic foramen to supply structures in the perineum



The sciatic nerve is the largest nerve in the body and is the continuation of the main part of the sacral plexus.

The sciatic nerve runs inferolaterally under cover of the gluteus maximus, midway between the greater trochanter and the ischial tuberosity

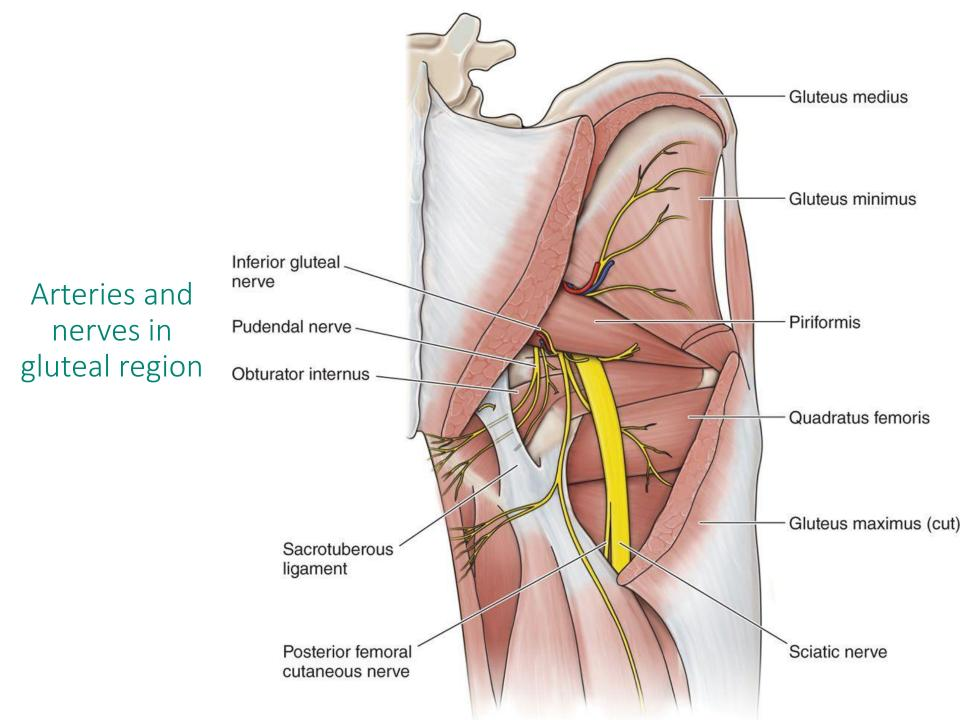

#### Suprapiriform hiatus :

superior gluteal a., v., n.

#### Infrapiriform hiatus:

inferior gluteal a., v., n. sciatic n. (committing a.) posterior femoral cut. n. internal pudendal a., v. pudendal n.

#### Lesser sciatic foramen :

internal pudendal a., v. pudendal n. They enter the ischiorectal fossa!

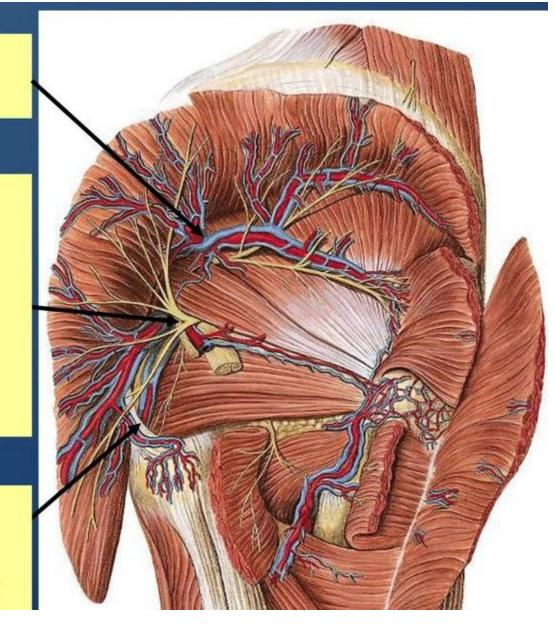



A pain in the buttock may result from compression of the sciatic nerve by the piriformis muscle (piriformis syndrome). Incomplete section of the sciatic nerve (e.g., from a stab wound) may also involve the inferior gluteal and/or the posterior femoral cutaneous nerves. Recovery from a sciatic lesion is slow and usually incomplete.



With respect to the sciatic nerve, the buttock has a side of safety (its lateral side) and a side of danger (its medial side). Wounds or surgery on the medial side may injure the sciatic nerve and its branches to the hamstrings. Paralysis of these muscles results in impairment of thigh extension and leg flexion.



The arteries of the gluteal region arise, directly or indirectly, from the internal iliac arteries, but the patterns of origin are variable. The major gluteal branches of the internal iliac artery are the superior and inferior gluteal arteries and the internal pudendal artery.



The superior and inferior gluteal arteries leave the pelvis through the greater sciatic foramen and pass superior and inferior to the piriformis, respectively. The internal pudendal artery enters the gluteal region through the greater sciatic foramen inferior to the piriformis and enters the perineum through the lesser sciatic foramen.

### Vessels and nerves in gluteal region



The veins of the gluteal region are tributaries of the internal iliac veins that drain blood from the gluteal region. The superior and inferior gluteal veins accompany the corresponding arteries through the greater sciatic foramen, superior and inferior to the piriformis, respectively. They communicate with tributaries of the femoral vein, thereby providing an alternate route for the return of blood from the lower limb.

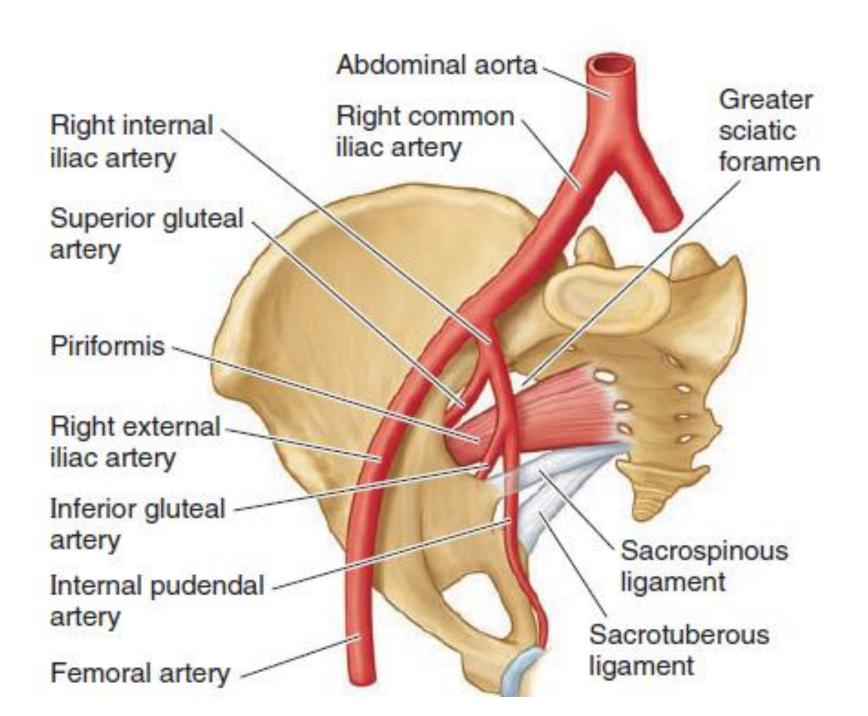

### Arteries of gluteal and posterior thigh regions

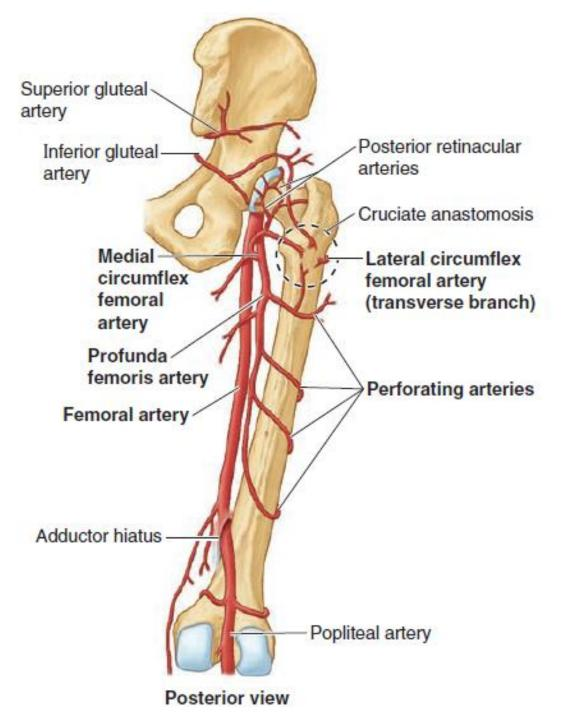

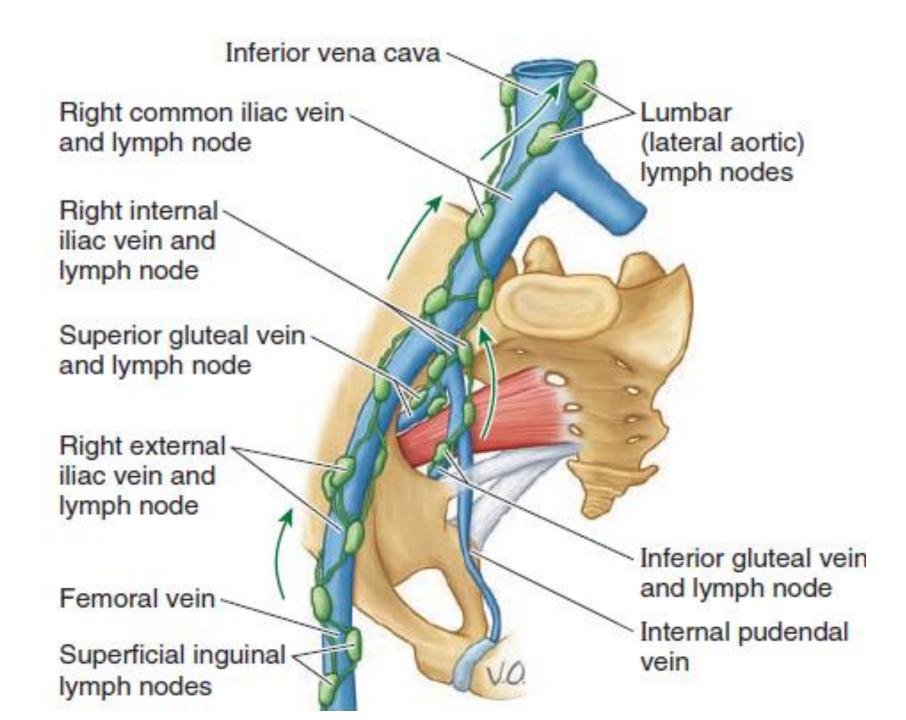

L4 L5 Lumbosacral trunk Superior gluteal nerve Greater sciatic S1 Sacrum foramen Piriformis S2 Inferior gluteal **S**3 nerve Sciatic nerve Sacrospinous ligament Nerve to quadratus femoris Pudendal nerve

# Intragluteal Injections



The gluteal region is a common site for intramuscular injection of drugs because the gluteal muscles are thick and large, providing a large area for venous absorption of drugs. Injections into the buttock are safe only in the superolateral quadrant of the buttock. Complications of improper technique include nerve injury, hematoma, and abscess formation.

# Intragluteal Injections

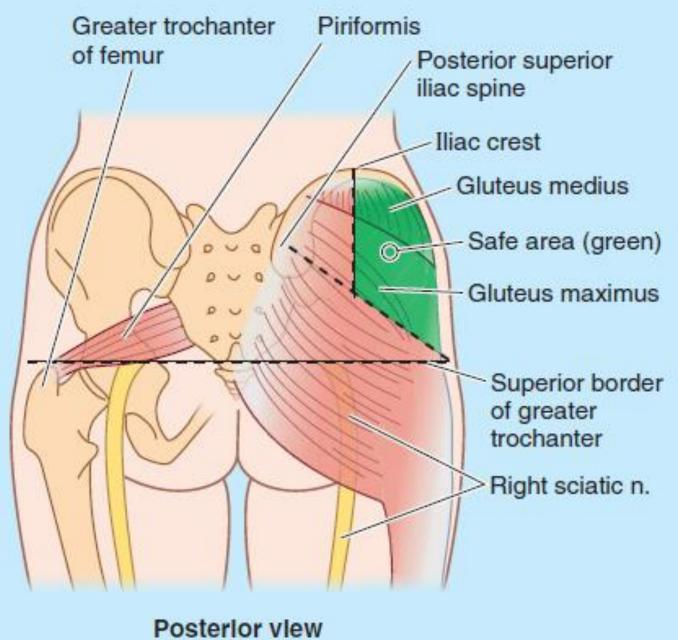

Safe area (green) for intragluteal injections

## Dorsogluteal and ventrogluteal injections



## **Gluteal Intramuscular Injection** Tubercle of iliac crest Site of posterior superior iliac spine Summit of iliac crest Site of safe area for injection Safe area for injection Anterior superior iliac spine Site of greater trochanter Gluteus maximus Sciatic nerve Location of sciatic **Biceps femoris** nerve Tibial nerve

2006 Moore & Dalley COA



The hip joint forms the connection between the lower limb and the pelvic girdle. It is a strong, stable multiaxial ball and socket type of synovial joint. The femoral head is the ball, and the acetabulum is the socket. This joint is designed for stability over a wide range of movement. During standing, the weight of the upper body is transferred through the hip bones to the heads of the femurs.



Туре	Synovial ball and socket; multiaxial
Articular surfaces	Head of femur, lunate surface of acetabulum
Ligaments	Capsular: iliofemoral, pubofemoral, ischiofemoral Intracapsular: transverse ligament of the acetabulum, ligament of the head of the femur
Innervation	Femoral nerve, obturator nerve, superior gluteal nerve, nerve to quadratus femoris
Blood supply	Medial and lateral circumflex femoral arteries, obturator artery, superior and inferior gluteal arteries
Movements	Flexion, extension, abduction, adduction, external rotation, internal rotation and circumduction

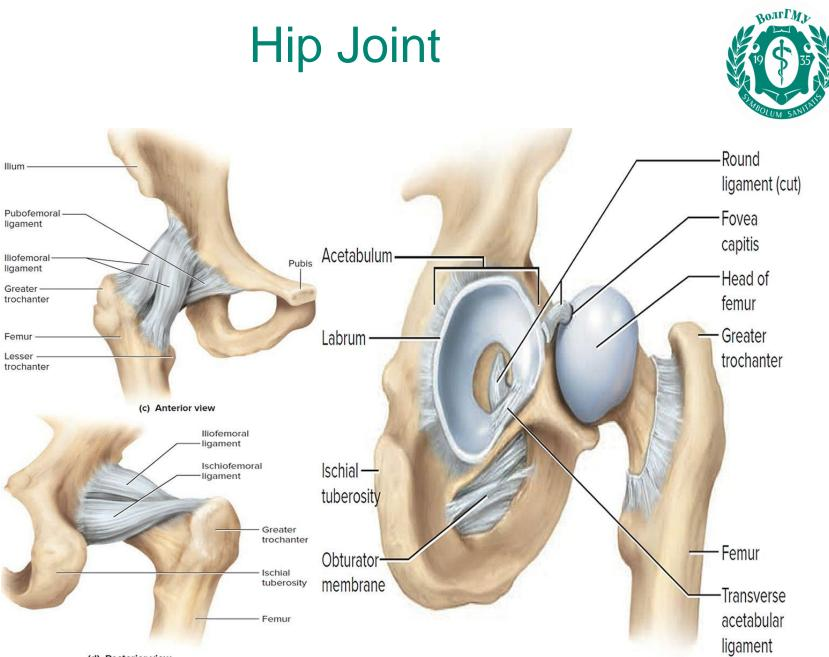



The rim of the acetabulum consists of a semilunar articular part covered with articular cartilage, the lunate surface of the acetabulum. Because the depth of the acetabulum is increased by the fibrocartilaginous acetabular labrum (L. labrum, lip) and the transverse acetabular ligament (bridging the acetabular notch), more than half of the head fits within the acetabulum. Centrally, a deep nonarticular part, the acetabular fossa, is formed mainly by the ischium.

– Iliofemoral ligament

Anterior view

Groove for obturator externus

Position of free edge of joint capsule

Posterior view

волгГМ



The round head of the femur articulates with the cup-like acetabulum of the hip bone. The head is covered with articular cartilage, except for the pit or fovea for the ligament of the head of femur. The external fibrous layer of the joint capsule attaches proximally on the hip bone to the bony rim of the acetabulum and the transverse acetabular ligament.



Distally, it attaches to the femoral neck only anteriorly at the intertrochanteric line and at the root of the greater trochanter. Posteriorly, the fibrous layer has an arched border that crosses the neck proximal to the intertrochanteric crest but is not attached to it. The joint capsule covers approximately the proximal two thirds of the neck of the femur posteriorly.

## Greater sciatic foramen

Sacrospinous ligament

Acetabular rim

/Ischiofemoral ligament

Greater trochanter Orbicular zone Intertrochanteric crest Lesser sciatic foramen Lesser trochanter

Most fibers of the fibrous layer take a spiral course from the hip bone to the intertrochanteric line; some deep fibers, most marked in the posterior part of capsule, wind circularly around the neck, forming an **orbicular zone** 

Ischial tuberosity

Sacrotuberous

ligament



The hip joint is reinforced:

- Anteriorly and superiorly by the strong Y-shaped iliofemoral ligament (Bigelow ligament),
- Inferiorly and anteriorly by the pubofemoral ligament,
- Posteriorly by the weak ischiofemoral ligament



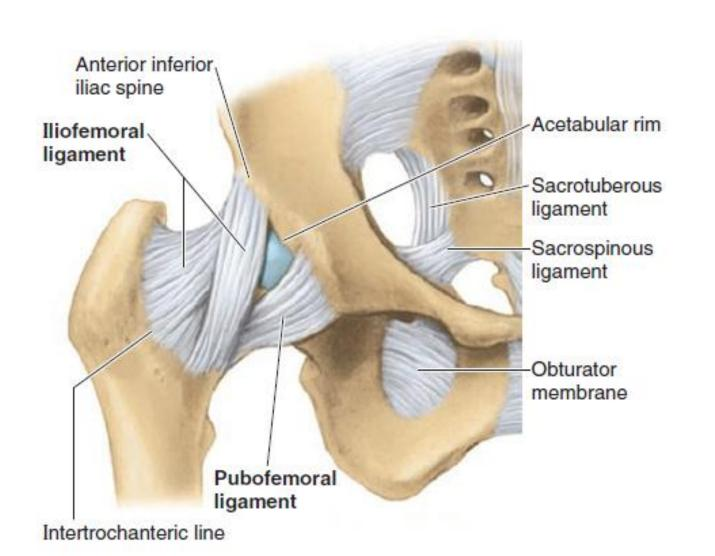

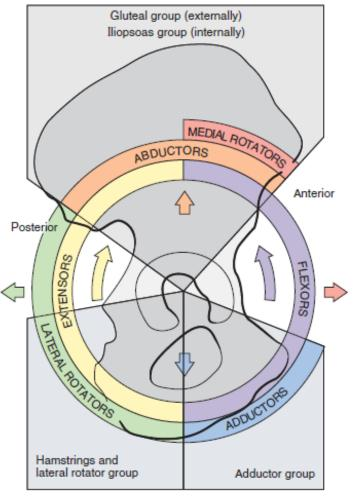

#### **Diagrammatic lateral view**

#### Circular Zones =

The zones represent the position of origin of functional groups relative to center of femoral head in acetabulum (point of rotation). Pull is applied on the femur (femoral trochanters or shaft) from these positions.

#### Colored Arrows =

The curved arrows show the direction of rotation of femoral head and neck caused by activity of extensors and flexors. The short arrows indicate the direction of movement of the femoral neck and greater trochanter caused by activity of the lateral/medial rotators and abductors/adductors.

#### Functional groups of muscles acting at hip joint

### Flexors

Flexors	
Iliopsoas Sartorius Tensor fasciae latae Rectus femoris tendon Pectineus Adductor longus Adductor brevis Adductor magnus—anterior part Gracilis	
Adductors	
Pectineus Adductor longus Adductor brevis Adductor magnus Obturator externus Gracilis	
Lateral rotators	
Obturator externus and internus Piriformis Gemelli Quadratus femoris Gluteus maximus (Gluteus medius and minimus)	
Extensors	
Gluteus maximus Hamstrings: Semitendinosus Semimembranosus Long head, biceps femoris Adductor magnus—posterior part	
Abductors	
Gluteus medius Gluteus minimus Tensor fasciae latae	
Medial rotators	
Gluteus medius Gluteus minimus Tensor fasciae latae	



## **Hip movements**

Hip movements are flexion-extension, abduction- adduction, medial-lateral rotation, and circumduction. Movements of the trunk at the hip joints are also important, such as those occurring when a person lifts the trunk from the supine position during sit-ups or keeps the pelvis level when one foot is off the ground.



The arteries supplying the hip joint are the medial and lateral circumflex femoral arteries, which are usually branches of the profunda femoris artery but are occasionally branches of the femoral artery. The main blood supply is from the retinacular arteries arising as branches from the circumflex femoral arteries (especially the medial circumflex femoral artery).

Artery to the head of femur, a branch of the obturator artery that traverses the ligament of the head



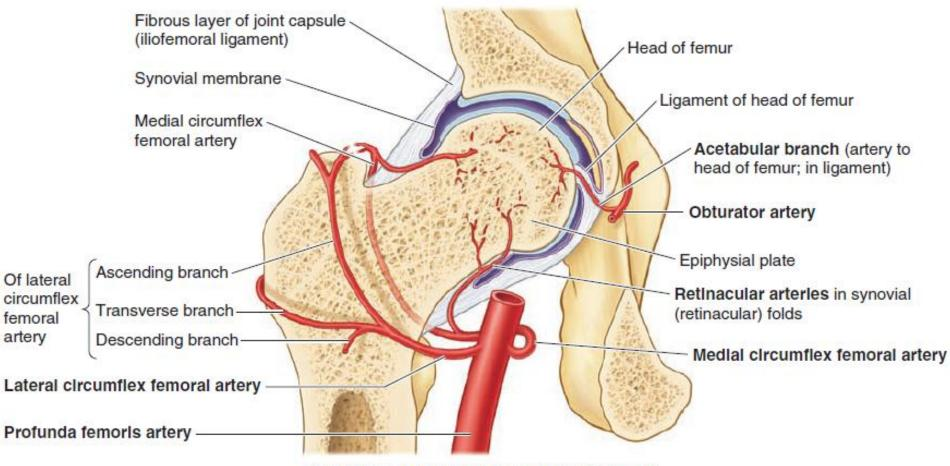

Anterior view of coronally sectioned hip joint



Fracture of the neck of the femur often disrupts the blood supply to the head of the femur. The medial circumflex femoral artery supplies most of the blood to the head and neck of the femur. Its retinacular arteries often are torn when the femoral neck is fractured or the hip joint is dislocated. In some cases, the blood supplied to the femoral head through the artery to the ligament of the femoral head may be the only remaining source of blood to the proximal fragment.



This artery is frequently inadequate for maintaining the femoral head; consequently, the fragment may undergo avascular necrosis (AVN—also called osteonecrosis), the result of deficient blood supply. These fractures are especially common in individuals older than 60 years of age, especially in women because their femoral necks are often weak and brittle as a result of osteoporosis.

## Hip Joint. Innervation.



Hilton law states that the nerve supplying the muscles extending directly across and acting at a given joint also innervate the joint. Therefore, the nerve supply of the hip joint is from the

- Femoral nerve or its muscular branches, anteriorly
- Obturator nerve, inferiorly
- Superior gluteal nerve, superiorly
- Nerve to quadratus femoris, posteriorly



Congenital dislocation of the hip joint is common, occurring in approximately 1.5 per 1,000 live births; it affects more girls and is bilateral in approximately half the cases. Dislocation occurs when the femoral head is not properly located in the acetabulum. The affected limb appears (and functions as if) shorter because the dislocated femoral head is more superior than on the normal side, resulting in a positive Trendelenburg sign (hip appears to drop to one side during walking). Inability to abduct the thigh is characteristic of congenital dislocation.

## Positive Trendelenburg sign

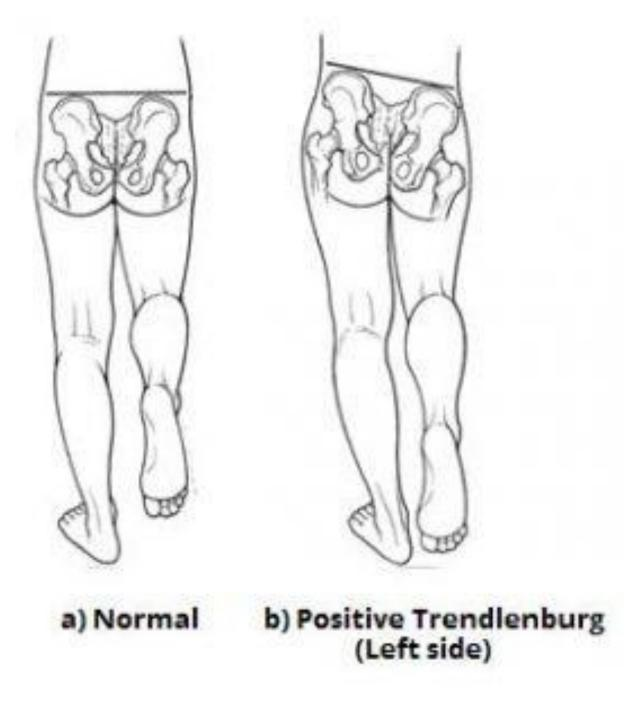

## **Roser-Nélaton line**



In anatomy, the Nelaton's Line (also known as the Roser-Nélaton line) is a theoretical line, in the moderately flexed hip, drawn from the anterior superior iliac spine to the tuberosity of the ischium.

It was named for German surgeon and ophthalmologist Wilhelm Roser and French surgeon Auguste Nélaton.

## Roser-Nélaton line

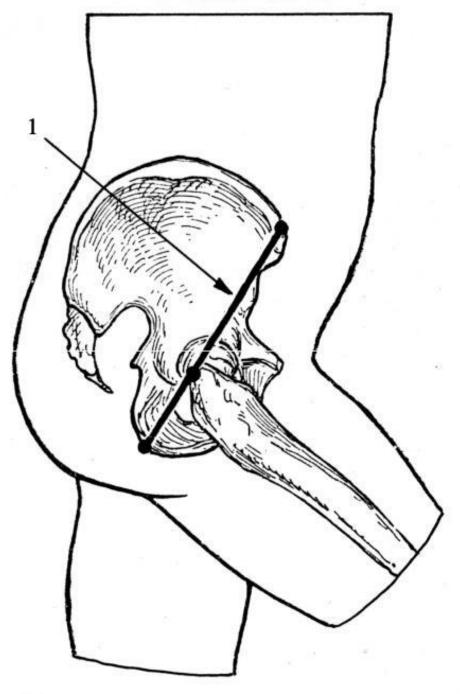

## **Roser-Nélaton line**



Normally the greater trochanter of the femur lies below this line, but in cases of iliac joint dislocation of the hip or fracture of the neck of the femur the trochanter is felt above or in the line.

Though the line can be of help for diagnosis of fractures, its practical value is disputed.



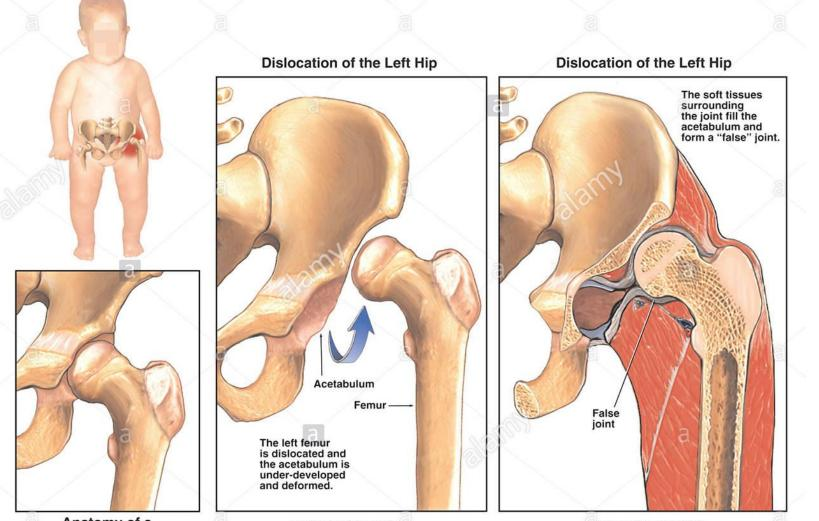

Anatomy of a Normal Left Hip

Anterior view of the left hip

Cut-away view of the left hip



Acquired dislocation of the hip joint is uncommon because this joint is so strong and stable. Nevertheless, dislocation may occur during an automobile accident when the hip is flexed, adducted, and medially rotated, the usual position of the lower limb when a person is riding in a car. Posterior dislocations are most common.



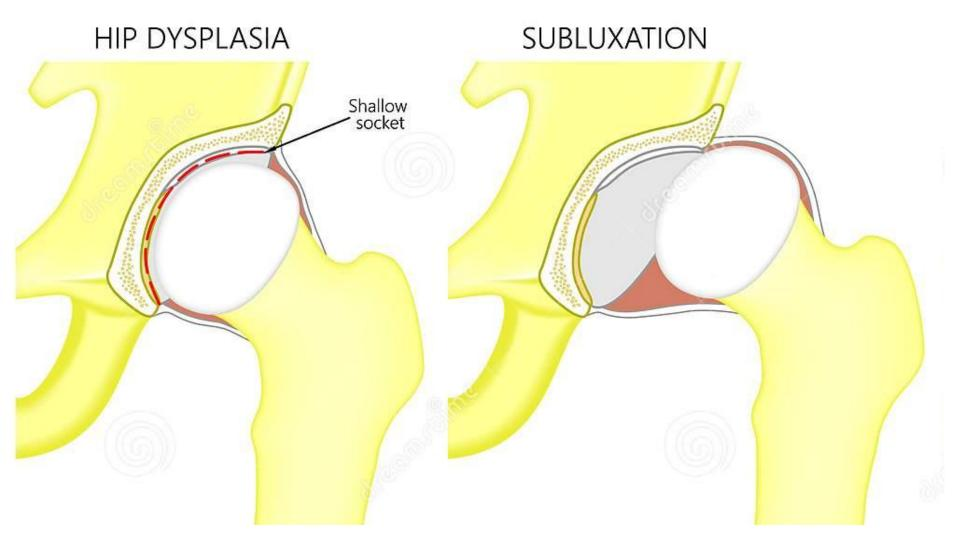

## DISLOCATION

## Dislocation of Hip Joint

# Surgical Hip Replacement



The hip joint is subject to severe traumatic injury and degenerative disease. Osteoarthritis of the hip joint, characterized by pain, edema, limitation of motion, and erosion of articular cartilage, is a common cause of disability. During hip replacement, a metal prosthesis anchored to the person's femur replaces the femoral head and neck and the acetabulum is often lined with a metal/plastic socket

## Surgical Hip Replacement



